

About the Author

Dr. Alvarez is a veterinarian specializing in parasitology and an assistant professor at the School of Veterinary Medicine, Pontificia Universidad Católica de Chile. His research interests include diagnostic, molecular epidemiology, and control of zoonotic parasites. Dr. Cancino-Faure is an associate professor and researcher at Universidad Católica del Maule. Her research interests include emerging and reemerging vectorborne diseases and transfusion-transmitted infectious diseases.

c.alvarezrojas@uc.cl; Beatriz Cancino-Faure, Laboratorio de Microbiología y Parasitología, Departamento de Ciencias Preclínicas, Facultad de Medicina, Universidad Católica del Maule, Talca, Chile; Avenida San Miguel 3605, Talca, Chile; email: bcancino@ucm.cl.

References

1. McCall JW, Genchi C, Kramer LH, Guerrero J, Venco L. Heartworm disease in animals and humans. *Adv Parasitol.* 2008; 66:193–285. [https://doi.org/10.1016/S0065-308X\(08\)00204-2](https://doi.org/10.1016/S0065-308X(08)00204-2)
2. Dantas-Torres F, Otranto D. Overview on *Dirofilaria immitis* in the Americas, with notes on other filarial worms infecting dogs. *Vet Parasitol.* 2020;282:109113. <https://doi.org/10.1016/j.vetpar.2020.109113>
3. Foreyt WJ. *Veterinary parasitology reference manual.* 5th edition. New York: John Wiley & Sons; 2013.
4. Magnis J, Lorentz S, Guardone L, Grimm F, Magi M, Naucke TJ, et al. Morphometric analyses of canine blood microfilariae isolated by the Knott's test enables *Dirofilaria immitis* and *D. repens* species-specific and *Acanthocheilonema* (syn. *Dipetalonema*) genus-specific diagnosis. *Parasit Vectors.* 2013;6:48. <https://doi.org/10.1186/1756-3305-6-48>
5. Casiraghi M, Anderson TJC, Bandi C, Bazzocchi C, Genchi C. A phylogenetic analysis of filarial nematodes: comparison with the phylogeny of *Wolbachia* endosymbionts. *Parasitology.* 2001;122:93–103. <https://doi.org/10.1017/S0031182000007149>
6. Casiraghi M, Bain O, Guerrero R, Martin C, Pocacqua V, Gardner SL, et al. Mapping the presence of *Wolbachia pipientis* on the phylogeny of filarial nematodes: evidence for symbiont loss during evolution. *Int J Parasitol.* 2004;34:191–203. <https://doi.org/10.1016/j.ijpara.2003.10.004>
7. UN Refugee Agency and International Organization for Migration. R4V: Regional Interagency Coordination Platform for Refugees and Migrants of Venezuela. 2022 [cited 2022 Jul 27]. <https://www.r4v.info>
8. Instituto Nacional de Estadísticas (Chile). Estimate of foreigners habitually resident in Chile as of December 31, 2020: methodological report [in Spanish]. 2021 Jul [cited 2022 Jul 27]. <https://www.inec.cl/docs/default-source/demografia-y-migracion/publicaciones-y-anuarios/migraci%C3%B3n-internacional/estimaci%C3%B3n-poblaci%C3%B3n-extranjera-en-chile-2018/estimaci%C3%B3n-poblaci%C3%B3n-extranjera-en-chile-2020-metodolog%C3%ADa.pdf>
9. D'Alessandro A. Prevalence of *Dirofilaria immitis* (Leidy, 1856) in hunting dogs from Aragua State [in Spanish]. *Rev Bras Med Vet.* 1971;24:109–30.
10. Guilarte DV, Gómez Martínez E, El Hen F, Guzmán R, Blondell D, Díaz MT, et al. Diagnosis of *Dirofilaria immitis* in Sucre Municipality, Sucre State, Venezuela [in Spanish]. *Bol Malariol Salud Ambient.* 2011;51:51–8.

Address for correspondence: Cristian A. Alvarez Rojas, Escuela de Medicina Veterinaria, Pontificia Universidad Católica de Chile, Vicuña Mackenna 4860, Macul, Santiago, Chile; email:

Relapsing Fever Caused by *Borrelia lonestari* after Tick Bite in Alabama, USA

Lai J. Vazquez Guillamet,¹ Grace E. Marx, William Benjamin, Peter Pappas, Nicole A.P. Lieberman, Kimo Bachiashvili, Sixto Leal, Joshua A. Lieberman

Author affiliations: University of Alabama, Birmingham, Alabama, USA (L.J. Vazquez Guillamet, W. Benjamin, P. Pappas, K. Bachiashvili, S. Leal); Centers for Disease Control and Prevention, Fort Collins, Colorado, USA (G.E. Marx); University of Washington School of Medicine, Seattle, Washington, USA (N.A.P. Lieberman, J.A. Lieberman)

DOI: <https://doi.org/10.3201/eid2902.221281>

We report an immunocompromised patient in Alabama, USA, 75 years of age, with relapsing fevers and pancytopenia who had spirochetemia after a tick bite. We identified *Borrelia lonestari* by using PCR, sequencing, and phylogenetic analysis. Increasing clinical availability of molecular diagnostics might identify *B. lonestari* as an emerging tickborne pathogen.

Tickborne diseases account for 77% of all vectorborne diseases reported in the United States, and incidence is increasing (1). The bacterium *Borrelia lonestari* was first detected in the lone star tick, *Amblyomma americanum*, in 1996 and has since been detected in both ticks and vertebrate hosts in many

¹Current affiliation: Barcelona Institute for Global Health, Barcelona, Spain.

southeastern states (2,3). When first discovered, *B. lonestari* was a proposed etiology of southern tick-associated rash illness after *A. americanum* tick bites, but extensive efforts to isolate the bacterium in rash biopsies were unsuccessful (4). We report the detection of *B. lonestari* in a patient with febrile illness after a tick bite, demonstrating the potential of this bacterium as a human pathogen.

In late April 2019, a 75-year-old man in Alabama sought care at The Kirklin Clinic of the University of Alabama (Birmingham, AL, USA) for extreme fatigue and relapsing fevers accompanied by chills, sweating, headache, and dizziness that had recurred 1 or 2 times each week for the previous 4 weeks. He had a history of low grade follicular non-Hodgkin lymphoma and was receiving maintenance rituximab therapy. The patient had not traveled out of Alabama for several years but reported that he had removed an attached tick 4 weeks before symptom onset. The patient's symptoms lasted ≈ 3 months before receiving a diagnosis. During this 3-month period, pancytopenia (lowest hemoglobin 9.3 g/dL; leukocytes, 2×10^9 cells/L; platelets, 120×10^9 /L), mildly elevated alkaline phosphatase (216 IU/L), and mild hepatosplenomegaly, noted by computed tomography scan, developed in the patient. Physical examination revealed no skin lesions, lymphadenopathy, or organomegaly. Although the patient was evaluated by the oncology department for suspected recurrent lymphoma, the pathology laboratory reviewed a peripheral blood smear and reported the presence of spirochetes (Appendix Figure, <https://wwwnc.cdc.gov/EID/article/29/2/22-1281-App1.pdf>). Empirical oral treatment (100 mg doxycycline 2 \times /d) was initiated immediately. After the first dose, a fever developed in the patient, and he became stuporous. Emergent evaluation for an acute cerebrovascular stroke was negative. The patient returned to his baseline state of health within 24 hours and completed a full 10-day course of doxycycline without additional

complications. His pancytopenia resolved in the subsequent months.

A blood sample from the patient was submitted to the University of Washington Medical Center Molecular Microbiology laboratory for broad-range bacterial PCR targeting the V1/V2 domains of the 16S rRNA gene (5). PCR yielded a high-quality 497-nt product (GenBank accession no. MN683828) that was sequenced and then classified by using BLAST (<https://blast.ncbi.nlm.nih.gov>) of sequences from GenBank and the reference laboratory's sequence database. The PCR product had 100% identity to 3 published 16S rRNA gene sequences from *B. lonestari* (GenBank accession nos. AY166715, AAY682921, and U23211) and 99.79% identity to another published 16S rRNA gene sequence from *B. lonestari* (GenBank accession no. AY682920) (Table). Percentage nucleotide identity of the patient sequence to other *Borrelia* spp. with high-confidence identifications was below the laboratory's standard threshold of 99.7% for species-rank classification.

Because the clinical taxonomic classification was determined by a single locus, we retrospectively generated a single-locus phylogeny by using representative V1/V2 16S rRNA gene sequences to evaluate confidence in the clinical result (Figure) (6). The V1/V2 16S rRNA phylogenetic analysis appropriately distinguished between *Borrelia* spp. causing Lyme disease and relapsing fever. We observed 2 well-resolved groups, and the bacterial sequence from the patient sample formed a high-confidence clade with *B. lonestari* sequences (bootstrap >0.95) (Figure). The *B. lonestari* clade was well-separated from other homogenous clades of *Borrelia* spp. causing relapsing fever, which had similarly high-confidence bootstrap values. The 2 clades most closely related to *B. lonestari* were *B. miyamotoi* and *B. theileri*, recapitulating published *Borrelia* relapsing fever group phylogeny (7).

Table. Summary of BLAST results for 16S rRNA gene sequences used to clinically identify bacteria found in the patient's blood sample in study of relapsing fever caused by *Borrelia lonestari* after tick bite in Alabama, USA*

Species	GenBank accession nos.	% Identity†	Confidence‡
<i>B. lonestari</i>	AY166715, AY682921, U23211	100%	Published
<i>B. lonestari</i>	AY682920	99.79%	Published
<i>B. turicatae</i>	NC_008710, NZ_CP015629	98.38%	RefSeq
<i>B. parkeri</i>	NZ_CP005851	98.38%	RefSeq
<i>B. venezuelensis</i>	MG651649	98.38%	Unpublished
<i>B. coriaceae</i>	NR_114544, NR_121718, NZ_CP005745	98.38%	Type
<i>B. miyamotoi</i>	AB900817, LC164096, LC164108	98.38%	Published
<i>B. hermsii</i>	NC_010673, NR_102957	97.78%	Type

*The V1/V2 hypervariable region of the 16S rRNA bacterial gene was amplified by PCR and BLAST (<https://blast.ncbi.nlm.nih.gov>) was used to align the patient's sequences with reference sequences in GenBank.

†Percentage identity with the 16S rRNA bacterial sequence from patient blood.

‡Confidence refers to level of curation for each reference sequence identified by using BLAST. Published indicates sequence record associated with peer-reviewed manuscript; RefSeq indicates records from curated GenBank RefSeq database (<https://www.ncbi.nlm.nih.gov/refseq>); Type indicates sequence from type material; unpublished indicates minimally curated direct submission to GenBank not associated with a peer-reviewed manuscript.

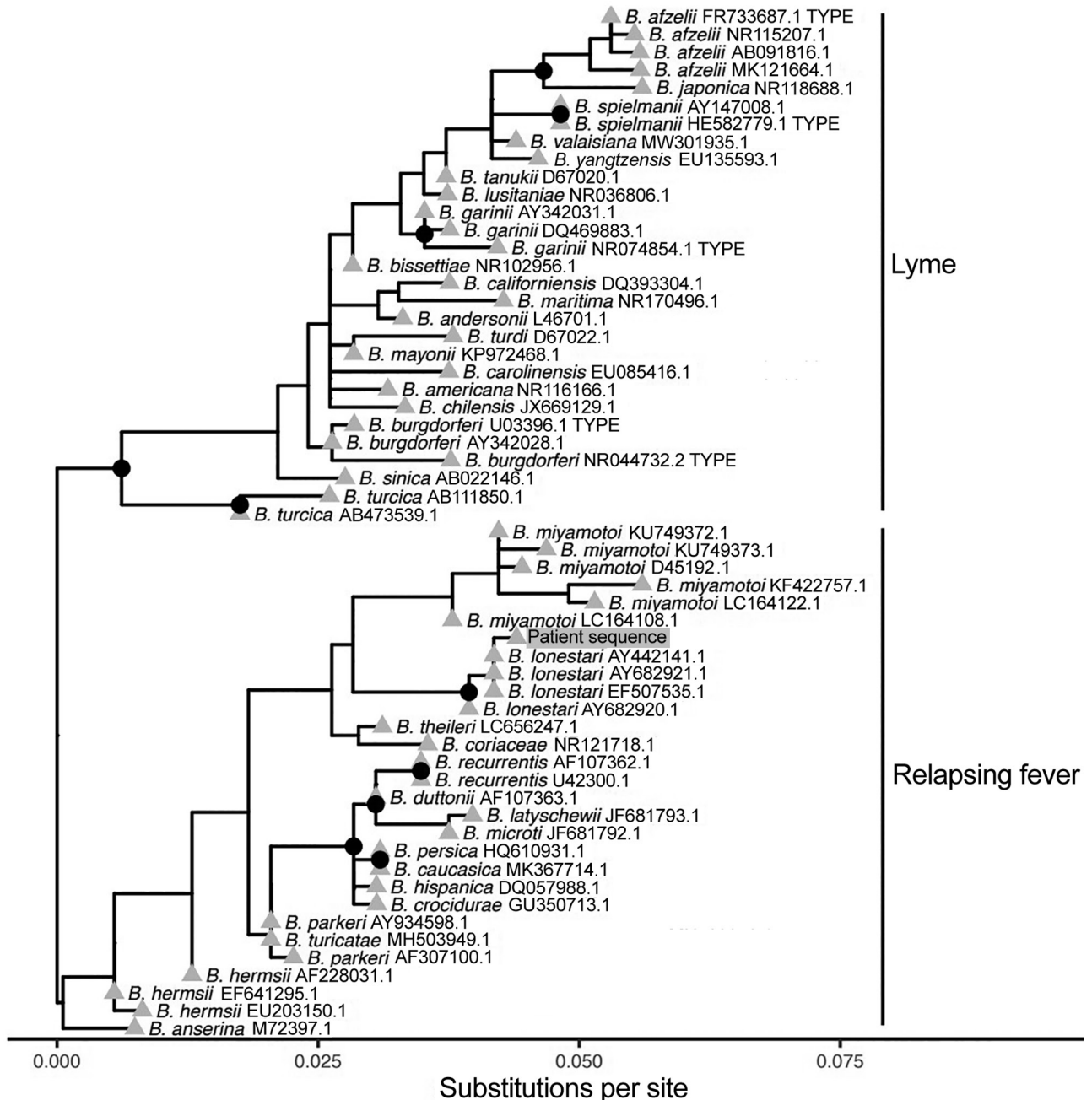

Figure. Phylogenetic analysis of bacterial sequence derived from patient's blood (gray shading) in study of relapsing fever caused by *Borrelia lonestari* after tick bite in Alabama, USA. Phylogenetic tree was constructed from representative V1/V2 regions of 16S rRNA gene sequences from different *Borrelia* spp. known to cause Lyme disease or relapsing fever. GenBank accession numbers are indicated after the species names. The bacterial sequence from the patient sample formed a high-confidence clade with *B. lonestari* sequences and was most closely related to *B. miyamotoi*. Nodes with >95% confidence bootstrap values are labeled with black circles, and branch tips are labeled with gray triangles.

The first reported human case of *B. lonestari* infection was identified in an elderly patient with an erythema migrans-like rash that developed after an *A. americanum* tick bite; PCR identified *B. lonestari* in both a skin biopsy and the removed tick (8). In contrast, the patient we report had a longer illness and

a pattern of relapsing fevers, absence of erythema migrans, and a possible Jarisch–Herxheimer reaction after initiation of antimicrobial therapy. *B. lonestari* has not been previously reported to cause tickborne relapsing fever, but this manifestation is not unexpected given the close homology to *B. miyamotoi*, the

cause of hard tick relapsing fever (9). The patient's immunocompromised condition from CD20 monoclonal antibody therapy might also have affected the patient's clinical manifestations.

The infrequency of reported *B. lonestari* infections despite the frequent isolation of the bacteria from host-seeking *A. americanum* ticks suggests that this species might have a lower pathogenic potential than other *Borrelia* spp. more often associated with human disease. However, this assumption is hindered by the difficult isolation of *B. lonestari* through classic laboratory methods, including culturing (2,10). This case and associated sequence analysis highlight the clinical utility of molecular diagnostics for patients with suspected tickborne diseases. Increasing availability of molecular diagnostics might enable *B. lonestari* to be identified as an emerging tickborne pathogen, particularly causing opportunistic infections among persons who are immunocompromised.

Acknowledgments

We thank Stefania Carmona for assistance in developing this manuscript.

The opinions expressed by the authors do not necessarily reflect the opinions of the institutions with which the authors are affiliated.

About the Author

Dr. Vazquez Guillamet is an infectious disease specialist and tropical medicine diplomate completing doctoral studies on medicine and translational research at the University of Barcelona and the Barcelona Institute for Global Health.

References

1. Paules CI, Marston HD, Bloom ME, Fauci AS. Tickborne diseases—confronting a growing threat. *N Engl J Med*. 2018;379:701–3. <https://doi.org/10.1056/NEJMp1807870>
2. Barbour AG, Maupin GO, Teltow GJ, Carter CJ, Piesman J. Identification of an uncultivable *Borrelia* species in the hard tick *Amblyomma americanum*: possible agent of a Lyme disease-like illness. *J Infect Dis*. 1996;173:403–9. <https://doi.org/10.1093/infdis/173.2.403>
3. Burkot TR, Mullen GR, Anderson R, Schneider BS, Happ CM, Zeidner NS. *Borrelia lonestari* DNA in adult *Amblyomma americanum* ticks, Alabama. *Emerg Infect Dis*. 2001;7:471–3. <https://doi.org/10.3201/eid0703.017323>
4. Wormser GP, Masters E, Liveris D, Nowakowski J, Nadelman RB, Holmgren D, et al. Microbiologic evaluation of patients from Missouri with erythema migrans. *Clin Infect Dis*. 2005;40:423–8. <https://doi.org/10.1086/427289>
5. Lee SA, Plett SK, Luetkemeyer AF, Borgo GM, Ohliger MA, Conrad MB, et al. *Bartonella quintana* aortitis in a man with AIDS, diagnosed by needle biopsy and 16S rRNA gene amplification. *J Clin Microbiol*. 2015;53:2773–6. <https://doi.org/10.1128/JCM.02888-14>
6. Katoh K, Standley DM. MAFFT multiple sequence alignment software version 7: improvements in performance and usability. *Mol Biol Evol*. 2013;30:772–80. <https://doi.org/10.1093/molbev/mst010>
7. Barbour AG. Phylogeny of a relapsing fever *Borrelia* species transmitted by the hard tick *Ixodes scapularis*. *Infect Genet Evol*. 2014;27:551–8. <https://doi.org/10.1016/j.meegid.2014.04.022>
8. James AM, Liveris D, Wormser GP, Schwartz I, Montecalvo MA, Johnson BJ. *Borrelia lonestari* infection after a bite by an *Amblyomma americanum* tick. *J Infect Dis*. 2001;183:1810–4. <https://doi.org/10.1086/320721>
9. Krause PJ, Schwab J, Narasimhan S, Brancato J, Xu G, Rich SM. Hard tick relapsing fever caused by *Borrelia miyamotoi* in a child. *Pediatr Infect Dis J*. 2016;35:1352–4. <https://doi.org/10.1097/INF.0000000000001330>
10. Varela AS, Luttrell MP, Howerth EW, Moore VA, Davidson WR, Stallnecht DE, et al. First culture isolation of *Borrelia lonestari*, putative agent of southern tick-associated rash illness. *J Clin Microbiol*. 2004;42:1163–9. <https://doi.org/10.1128/JCM.42.3.1163-1169.2004>

Address for correspondence: Joshua A. Lieberman, University of Washington, Department of Laboratory Medicine, Box 357110, 1959 NE Pacific St, NW120, Seattle, WA 98195-7110, USA; email: joshuaal@uw.edu

Nocardia neocaledoniensis as Rare Cause of Spondylodiscitis

Emeline Choquet, Veronica Rodriguez-Nava, François Peltier, Rodrigue Wankap-Mogo, Emmanuelle Bergeron, Cédric Joseph, Nadine Lemaitre

Author affiliations: Centre Hospitalier Universitaire, Amiens, France (E. Choquet, F. Peltier, R. Wankap-Mogo, C. Joseph, N. Lemaitre); Université Lyon 1, Lyon, France (V. Rodriguez-Nava, E. Bergeron).

DOI: <https://doi.org/10.3201/eid2902.221389>

Nocardia neocaledoniensis is a rare species of *Nocardia* bacteria, identified in 2004 in hypermagnesian ultramafic soil of New Caledonia. Culture of this opportunistic pathogen from spinal biopsy samples confirmed *N. neocaledoniensis* spondylodiscitis in an immunocompromised man. Isolation of this unusual species from spinal biopsy samples illustrates its underappreciated ability to cause invasive infection.

Relapsing Fever Caused by *Borrelia lonestari* after Tick Bite in Alabama, USA

Appendix



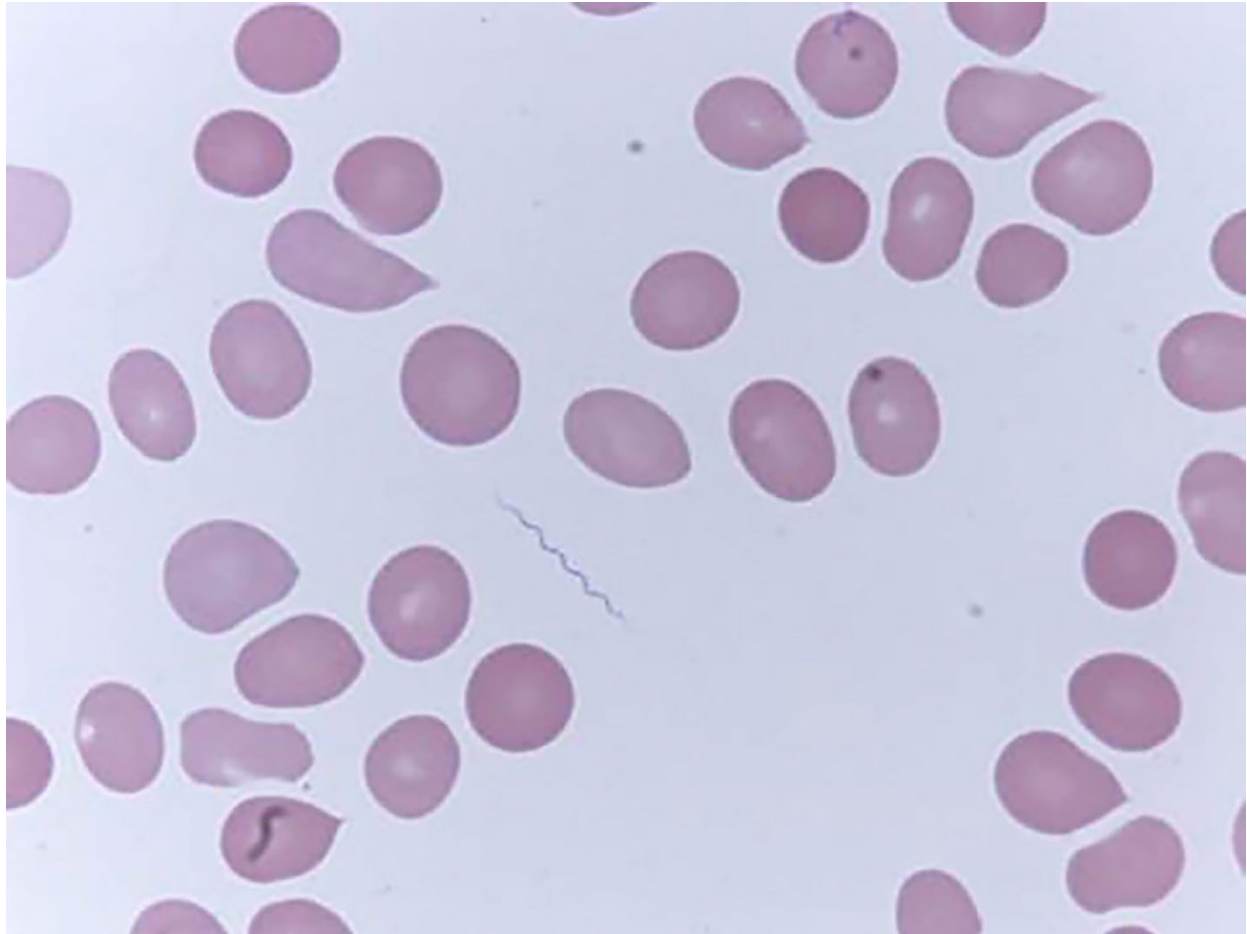

Appendix Figure. Microscopic image of spirochete bacteria found in patient's peripheral blood in study of relapsing fever caused by *Borrelia lonestari* after tick bite in Alabama, USA. Peripheral blood was collected before treatment with the antimicrobial drug doxycycline and smears were prepared for microscopic examination, original magnification $\times 1,000$.