Disseminated *Mycobacterium genavense*Infection in Patient with Adult-Onset Immunodeficiency

Technical Appendix.

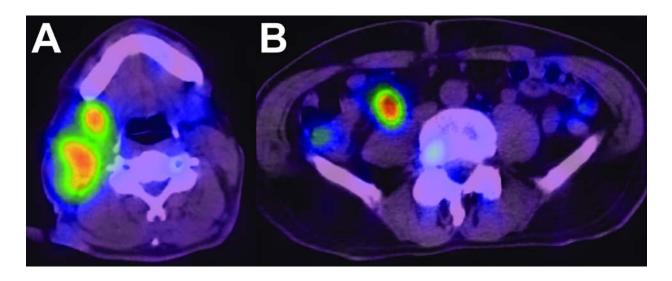

Technical Appendix Figure. Gallium-67 single-photon emission computed tomography/computed tomography showing high-intensity accumulation of *Mycobacterium genavense* in the right cervical (A) and ileocolic (B) lymph nodes of a 66-year-old previously healthy man.