Resolution of Novel Human Papillomavirus—induced Warts after HPV Vaccination

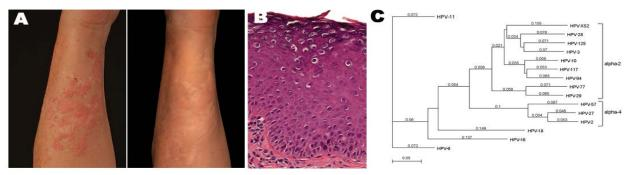

Technical Appendix

Technical Appendix Figure. Clinical picture of the right forearm of a splenectomized patient with disseminated warts before and after human papillomavirus (HPV) vaccination. A) Clinical appearance of the patient's forearm before HPV vaccination: numerous flat erythematous papules and plaques are present (June 2010). B) Clinical appearance of the patient's forearm 14 months after the third HPV vaccine dose (March 2012): all skin warts are cleared.