

Article DOI: <https://doi.org/10.3201/eid3004.240125>

*EID cannot ensure accessibility for supplementary materials supplied by authors. Readers who have difficulty accessing supplementary content should contact the authors for assistance.*

# Ocular Dirofilariasis in Migrant from Sri Lanka, Australia

## Appendix



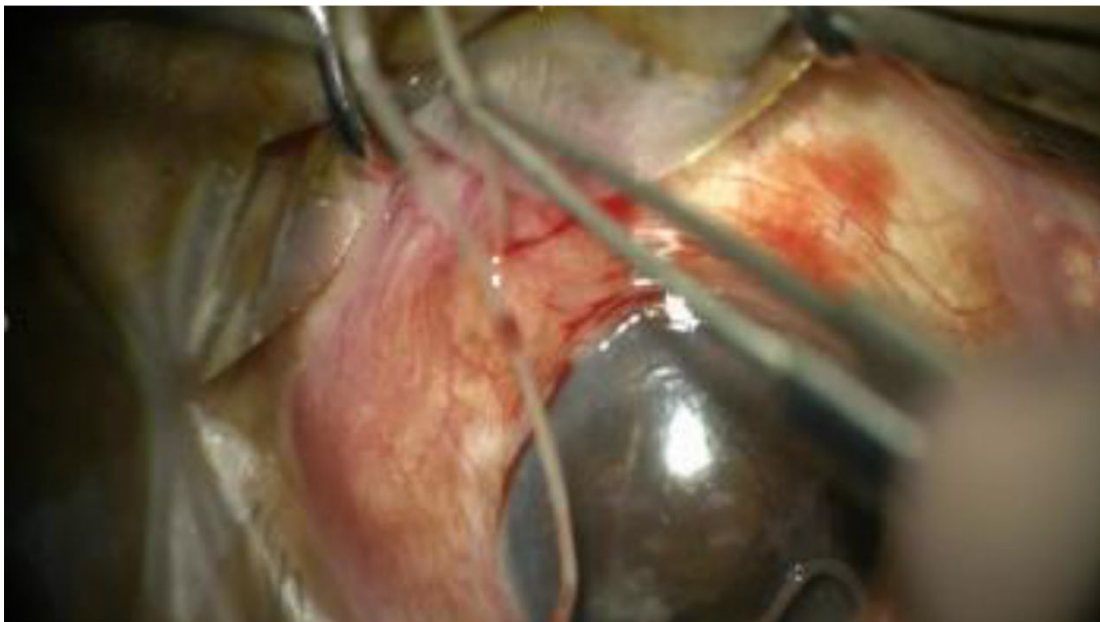

**Appendix Figure.** Surgical removal of subconjunctival infection by *Dirofilaria* sp. 'Hong Kong genotype' from a patient in Australia who recently migrated from Sri Lanka.