



A

I. D. LADINI



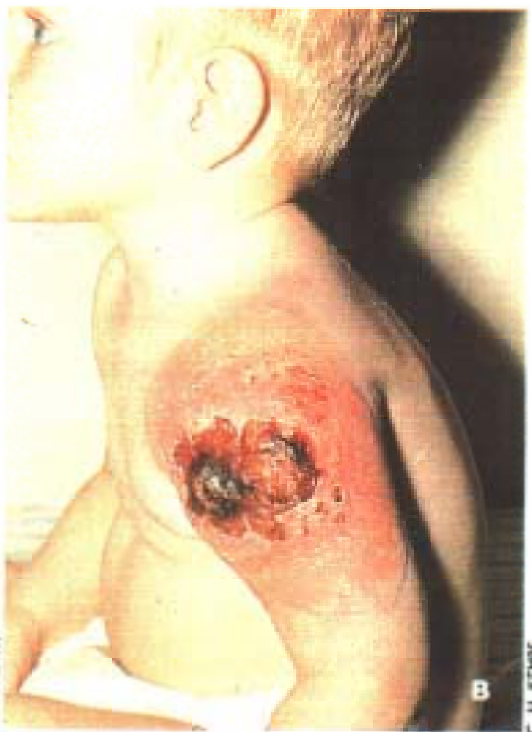

B

C. H. KENPE



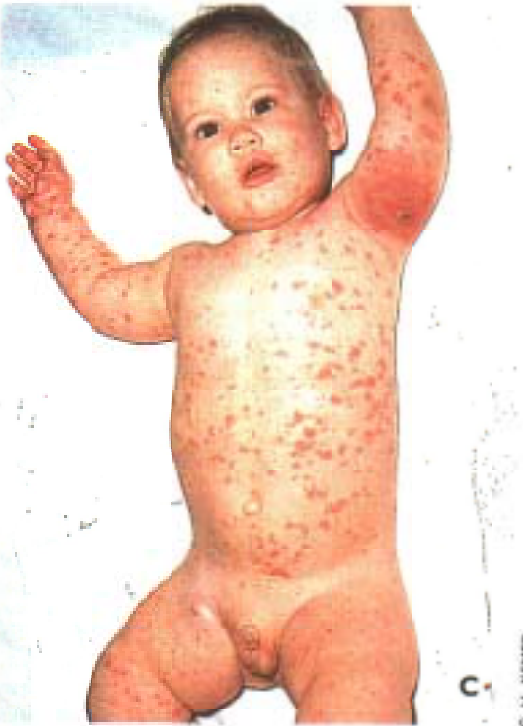

C

C. H. KENPE



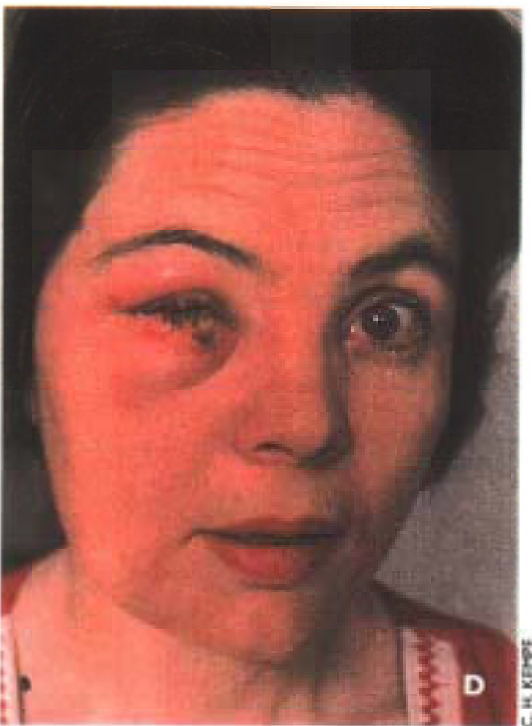

D

C. H. KENPE

Plate 7.8. Severe complications of vaccination. **A:** Eczema vaccinatum in the unvaccinated contact of a vaccinated sibling. **B:** Progressive vaccinia, which was fatal, in a child with an immunodeficiency. **C:** Generalized vaccinia, 10 days after vaccination; benign course, no scarring. **D:** Auto-inoculation with vaccinia virus.

Source:

Fenner, F., et al. Smallpox and its Eradication, World Health Organization Geneva, 1988.