About the Author

Dr. Guidoum is a researcher at the Ibn Khaldoun University, Zaârour, Algeria. His current research focuses on emerging infectious diseases in the livestock/wildlife interface in desertic areas in North Africa.

References

1. Estrada-Peña A, de la Fuente J. The ecology of ticks and epidemiology of tick-borne viral diseases. Antiviral Res. 2014;108:104–28. https://doi.org/10.1016/j.antiviral.2014.05.016
2. Temur AI, Kuhn JH, Pecor DB, Apanaskevich DA, Keshtkar-Jahromi M. Epidemiology of Crimean-Congo hemorrhagic fever (CCHF) in Africa—-underestimated for decades. Am J Trop Med Hyg. 2021;104:1978–90. https://doi.org/10.4269/ajtmh.20-1413
3. Kautman M, Tiar G, Papa A, Široký P. AP92-like Crimean-Congo hemorrhagic fever virus in *Hyalomma aegyptium* ticks, Algeria. Emerg Infect Dis. 2016;22:354–6. https://doi.org/10.3201/eid2202.151528
4. Faye B. How many large camelids in the world? A synthetic analysis of the world camel demographic changes. Pastoralism. 2020;10:25. https://doi.org/10.1186/s13570-020-00176-z
5. Arino O, Gross D, Ranera F, Leroy M, Bicheron P, Brockman C, et al. GlobCover: ESA service for global land cover from MERIS. 2007 IEEE Int Geosci Remote Sens Symp. 2007;2412–5. https://doi.org/10.1109/IGARSS.2007.4423328
6. Schulz A, Barry Y, Stoek F, Ba A, Schulz J, Haki ML, et al. Crimean-Congo hemorrhagic fever virus antibody prevalence in Mauritanian livestock (cattle, goats, sheep and camels) is stratified by the animal's age. PLoS Negl Trop Dis. 2021;15:e0009228. https://doi.org/10.1371/journal.pntd.0009228
7. Bouaicha F, Eisenbarth A, Elati K, Schulz A, Ben Smida B, Bouajila M, et al. Epidemiological investigation of Crimean-Congo haemorrhagic fever virus infection among the one-humped camels (*Camelus dromedarius*) in southern Tunisia. Ticks Tick Borne Dis. 2021;12:101601. https://doi.org/10.1016/j.ttbdis.2020.101601
8. Bedda H, Adamou A, Bouammar B, Babelhadj B. The decline of camel production systems in Algerian Northern Sahara—case of the basin of Ouargla, the M'zab and the Ziban [in French]. Livest Res Rural Dev. 2019;31:44.
9. Messina JP, Pigott DM, Golding N, Duda KA, Brownstein JS, Weiss DJ, et al. The global distribution of Crimean-Congo hemorrhagic fever. Trans R Soc Trop Med Hyg. 2015;109:503–13. https://doi.org/10.1093/trstmh/trv050
10. Mammeri A, Kayoueche FZ, Benmakhlouf A. Peri-urban breeding practice of one-humped camel (*Camelus Dromedarius*) in the Governorate of Biskra (Algeria); a new option. Journal of Animal Production Advances. 2014;4:403–15.

Microfilaremic *Dirofilaria repens* Infection in Patient from Serbia

Suzana Tasić-Otasevic, Milan Golubović, Simone Trichei, Dragan Zdravkovic, Radojičić Jordan, Simona Gabrielli

Author affiliations: University of Niš, Nis, Serbia (S. Tasić-Otasevic, M. Golubović); Public Health Institute, Nis (S. Tasić-Otasevic, D. Zdravkovic); University Clinical Center of Niš, Nis (M. Golubović); Sapienza University of Rome, Rome, Italy (S. Trichei, S. Gabrielli); Niš Military Hospital, Nis (R. Jordan)

DOI: https://doi.org/10.3201/eid2912.230796

We report a case of *Dirofilaria repens* infection causing microfilaremia in a patient from Serbia. Serum samples tested positive for *D. repens* IgG by ELISA. Our findings and those of others suggest the parasite's progressive adaptation to humans. Clinicians should be aware that microfilaremia can develop during *Dirofilaria* spp. infections.

Dirofilaria repens is a vectorborne filarial helminth of carnivores, mainly domesticated dogs (*1*). Humans are considered accidental hosts, in which the parasite induces local inflammation causing granulomatous reactions primarily detected in subcutaneous and ocular tissues. Because humans are not natural hosts, microfilariae are typically absent from peripheral blood; thus, diagnostic procedures require morphologic and molecular analyses of removed worms (*2*). Immunodiagnostic tests are being designed as potential alternatives to invasive diagnostic procedures (*3*). This parasite rarely evades the human host's immune system to reach sexual maturity. The literature reports 22 cases of human *D. repens* microfilaremia, of which several have been confirmed through molecular examination (*3,4*). We describe a case of human dirofilariasis with circulating microfilariae in a patient from Serbia.

A 43-year-old professional soldier in the army of Serbia was first seen for a walnut-sized swelling accompanied by itching on the inner side of his thigh, which we promptly treated with ciprofloxacin (1 g/d) for 14 days. Two months after the initial swelling, the patient noted another similar protuberance on his inner thigh that migrated toward the back of the thigh every 2–3 days. An ultrasound detected a 13.5 × 8 mm subcutaneous nodule. Biochemical analyses of the patient's blood and blood cell counts were within reference ranges,

including eosinophil levels; however, surgical intervention was required 1 month after the ultrasound to excise the nodule and investigate its origin. Examination of the removed nodule revealed a *Dirofilaria repens*–like specimen. Twenty days after nodule removal, the percentage of eosinophils in the patient's peripheral blood increased to 14%. We performed a modified Knotts test on EDTA blood, which revealed the presence of 2 microfilariae/mL. The mean microfilaria body length was 377–378 µm and mean width was 7.35–7.6 µm; they had no sheath but had obtuse cervical ends, 2–3 separate nuclei in the head space, and nuclei-free filiform tails (Figure).

We used species-specific PCR that amplified a portion of the cytochrome oxidase subunit 1 gene, *cox1*, to confirm the microfilariae were *D. repens* (Appendix, https://wwwnc.cdc.gov/EID/article/29/12/23-0796-App1.pdf). BLAST (https://blast.ncbi.nlm.nih.gov) analysis of the nucleotide sequence revealed a 97%–100% identity with published sequences of *D. repens* (Appendix Figure). We deposited the sequence in GenBank (accession no. OR426928.1). We constructed a maximum-likelihood phylogenetic tree of *cox1* sequences from this study and representative *D. repens* isolates from animals and humans in Europe by using MEGA version 11 software (5) and the Kimura 2-parameter distance model. We assessed the robustness of nodes by using 500 bootstrap replicates; *Ascaris lumbricoides* (GenBank accession no. AB591801.1) was the outgroup (Appendix Figure).

We used ELISAs to detect *Dirofilaria* spp. IgG. Cutoff optical densities were 1.8 for the commercial *Acanthocheilonema viteae* IgG ELISA kit (Bordier, http://www.bordier.ch), which detects IgG against various filarial nematodes in human serum, and 2.3 for an in-house ELISA (Appendix).

Two months after the *D. repens* diagnosis, the patient had an eosinophil count within reference ranges. No further microfilariae were detected in peripheral blood smears during monitoring.

Dirofilaria spp. infections are increasing globally, posing a substantial threat to pets, particularly dogs (1). The rising number of human dirofilariasis cases underscores the need for large-scale epidemiologic studies to establish effective preventive measures (1,4). Although humans are generally regarded as unsuitable hosts for *D. repens*, detection of single subadult or adult worms in humans is not uncommon (3). The worms can infrequently develop into mature adults, mate, and produce microfilariae, which can potentially enter the bloodstream in human hosts. Diagnosis involves morphologic and molecular analyses,

but surgical removal of the worm and specialized equipment are required (2). Serologic tests detect specific antibodies, providing a more reliable epidemiologic picture of the zoonosis within a study area (3).

Several protocols are available to investigate seroreactivity in humans (6,7), but antibody responses might not be detected until the nematode has migrated internally from subcutaneous tissue (8). Localization of larvae in ocular tissue might confer greater protection for the parasite, leading to a low predictive positive value for diagnosing *Dirofilaria* spp. infection (9).

No established treatment protocols exist for dirofilariasis or microfilaremia, leaving therapeutic decisions to physicians. Surgery is the primary treatment, accompanied by adjuvant therapy options, such as ivermectin, albendazole, or diethylcarbamazine. Doxycycline, a treatment for *Wolbachia* endosymbionts, has been used (9). In this case, we considered anthelmintics after surgical removal and microfilariae detection but chose continuous monitoring. Two months after diagnosis, the patient's health was satisfactory, and he had no symptoms or complications from the infection.

In conclusion, we report a case of *D. repens* microfilaremia in a professional soldier frequently exposed to vector biting because of prolonged outdoor activities during military training in northern Serbia, a dirofilariasis-endemic area (10). The presence of circulating microfilariae highlighted by this and previous studies shows the parasite's progressive adaptation to humans and suggests a potential role for humans as a definitive *D. repens* host. Although a role for humans as an infection reservoir remains to be clarified, clinicians should be aware that microfilaremia can develop during *Dirofilaria* spp. infections.
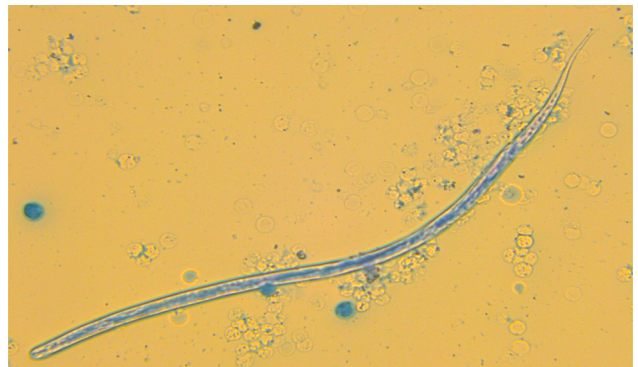

Figure. Microscopic image of *Dirofilaria repens* microfilaria in case study of microfilaremic *D. repens* infection in patient from Serbia. A blood sample from the patient was processed and stained with methylene blue. Scale bar indicates 200 µm.

About the Author

Dr. Tasić-Otasevic is a professor in the Department of Microbiology and Immunology, University of Niš, and Department of Microbiology and Parasitology, Public Health Institute. Her research interests are clinical and diagnostic microbiology, skin and genital infections, antimicrobial resistance, fungal pathogens, vectorborne zoonosis, and health promotion.

References

1. Genchi C, Kramer LH. The prevalence of *Dirofilaria immitis* and *D. repens* in the Old World. Vet Parasitol. 2020;280:108995. https://doi.org/10.1016/j.vetpar.2019.108995
2. Gabrielli S, Mangano V, Furzi F, Oliva A, Vita S, Poscia R, et al. Molecular identification of new cases of human dirofilariosis (*Dirofilaria repens*) in Italy. Pathogens. 2021;10:251. https://doi.org/10.3390/pathogens10020251
3. Simón F, Diosdado A, Siles-Lucas M, Kartashev V, González-Miguel J. Human dirofilariosis in the 21st century: a scoping review of clinical cases reported in the literature. Transbound Emerg Dis. 2022;69:2424–39. https://doi.org/10.1111/tbed.14210
4. Pupić-Bakrač A, Pupić-Bakrač J, Beck A, Jurković D, Polkinghorne A, Beck R. *Dirofilaria repens* microfilaremia in humans: case description and literature review. One Health. 2021;13:100306. https://doi.org/10.1016/j.onehlt.2021.100306
5. Tamura K, Stecher G, Kumar S. MEGA11: molecular evolutionary genetics analysis version 11. Mol Biol Evol. 2021;38:3022–7. https://doi.org/10.1093/molbev/msab120
6. Ciuca L, Simòn F, Rinaldi L, Kramer L, Genchi M, Cringoli G, et al. Seroepidemiological survey of human exposure to *Dirofilaria* spp. in Romania and Moldova. Acta Trop. 2018;187:169–74. https://doi.org/10.1016/j.actatropica.2018.07.012
7. Savić S, Stosic MZ, Marcic D, Hernández I, Potkonjak A, Otasevic S, et al. Seroepidemiological study of canine and human dirofilariasis in the endemic region of northern Serbia. Front Vet Sci. 2020;7:571. https://doi.org/10.3389/fvets.2020.00571
8. Otranto D, Eberhard ML. Zoonotic helminths affecting the human eye. Parasit Vectors. 2011;4:41. https://doi.org/10.1186/1756-3305-4-41
9. Simón F, Siles-Lucas M, Morchón R, González-Miguel J, Mellado I, Carretón E, et al. Human and animal dirofilariasis: the emergence of a zoonotic mosaic. Clin Microbiol Rev. 2012;25:507–44. https://doi.org/10.1128/CMR.00012-12
10. Tasić-Otašević S, Savić S, Jurhar-Pavlova M, Stefanovska J, Stalević M, Ignjatović A, et al. Molecular survey of *Dirofilaria* and *Leishmania* species in dogs from central Balkan. Animals (Basel). 2022;12:911. https://doi.org/10.3390/ani12070911

Anthropogenic Transmission of SARS–CoV-2 from Humans to Lions, Singapore, 2021

Yin Cheong Aden Ip, Adrian Tan, Jasmine Ong, Charlene Judith Fernandez, Clara Lau, Wai Kwan Wong, Siow Foong Chang, Him Hoo Yap, Kenneth B.H. Er

Author affiliation: National Parks Board, Singapore

DOI: https://doi.org/10.3201/eid2912.221916

In Singapore, 10 captive lions tested positive for SARS-CoV-2 by real-time PCR. Genomic analyses of nanopore sequencing confirmed human-to-animal transmission of the SARS-CoV-2 Delta variant. Viral genomes from the lions and zookeeper shared a unique spike protein substitution, S:A1016V. Widespread SARS-CoV-2 transmission among humans can increase the likelihood of anthroponosis.

We investigated natural SARS-CoV-2 infection in captive African (*Panthera leo*) and Asiatic (*Panthera leo persica*) lions at a zoo in Singapore during increased Delta variant community infections. Understanding virus dynamics in different hosts is crucial for preventing interspecies transmission and protecting endangered species (*1,2*).

We studied 14 lions, 9 Asiatic and 5 African, that were housed in separate enclosures. On November 6, 2021, respiratory signs developed in a male Asiatic lion (AS-M1) (Appendix 1, https://wwwnc.cdc.gov/EID/article/29/12/22-1916-App1.pdf). On November 7, three Asiatic lionesses (AS-F1, AS-F2, and AS-F3) in the same enclosure exhibited similar clinical signs. A male African lion (AF-M3) in a separate enclosure developed clinical signs on November 8.

Eighteen zookeepers cared for and had close (within ≈1 m) but not direct contact with the lions. Six zookeepers tested COVID-19–positive beginning November 1, 2021, and 4 experienced mild respiratory symptoms starting on November 2.

To minimize stress on the animals, only 2 lions that had more severe signs, AS-M1 and AS-F1, were anesthetized for nasal and oropharyngeal sample collection on November 8. On November 9, we confirmed SARS-CoV-2 infection in the lions by real-time reverse transcription PCR (rRT-PCR); cycle quantitation (Cq) values were <40. Nasal swab samples from AS-M1 and AS-F1 had the highest viral loads (Cq 23.05 for AS-M1, 24.47 AS-F1). We conducted noninvasive infection monitoring for 3 weeks by collecting

Microfilaremic *Dirofilaria repens* Infection in Patient from Serbia

Appendix

Additional Methods

Knott concentration technique

The modified Knotts technique was used to concentrate and detect microfilariae as previously described (*1*). In brief, 1 mL of EDTA blood was mixed with 9 mL of distilled water in a 15 mL tube. The tube was gently inverted 4 times to mix the solution and then centrifuged for 3 min at 1500×g. The supernatant was poured off and 1–2 drops of 1% methylene blue were added. A drop of the sediment was placed on a glass slide and covered with a coverslip. The slide was examined under a microscope at magnification ×100 to assess the presence of microfilariae and at ×400 to observe morphologic features.

Molecular Analysis

An ≈650-bp fragment of the mitochondrial *cox1* gene locus was amplified by PCR using the primers COIintF (5′-TGATTGGTGGTTTTGGTAA-3′) and COIintR (5′-ATAAGTACGAGTATCAATATC-3′) (*2,3*). PCR was performed in a final volume of 25 μL containing 2 μL of extracted DNA, 2.5 μL of 10X buffer, final concentration of 1.5 mM $MgCl_2$, 0.2 mM of each deoxynucleotide triphosphate, 1 mM of each primer, and 1 unit of BIOTAQ DNA polymerase (Bioline, https://www.bioline.com), diluted to 25 μL with double-distilled water. To test the specificity of the reaction, 2 μL of DNA extracted from a known *Dirofilaria repens* specimen was used as a positive control, and 2 μL of double-distilled water was included as a negative control in each PCR run. The amplification was performed in a thermocycler (Bio-Rad Laboratories, https://www.bio-rad.com) by using the following cyclic program: initial denaturation at 94°C for 10 min; then 5 cycles of further denaturation at 94°C for 30 s, annealing

at 52°C for 45 s, and extension at 72°C for 1 min; then 30 cycles of further denaturation at 94°C for 30 s, annealing at 54°C for 45 s, and extension at 72°C for 1 min; then a final extension for 7 min at 72°C. The PCR products were separated on a 1.2% agarose gel stained with SafeView (NBS Biologicals, https://www.nbsbio.co.uk) that underwent electrophoresis at 100 volts for 45 min and was visualized on a UV transilluminator (Bio-Rad Laboratories). An amplicon of the expected size was directly sequenced by Bio-Fab Research (https://www.biofabresearch.com). The resulting chromatogram was analyzed and edited by using Chromas version 2.33 software (Technelysium Pty Ltd, https://technelysium.com.au). The nucleotide sequence was compared with previously published *D. repens* sequences deposited in GenBank by using BLAST (https://blast.ncbi.nlm.nih.gov).
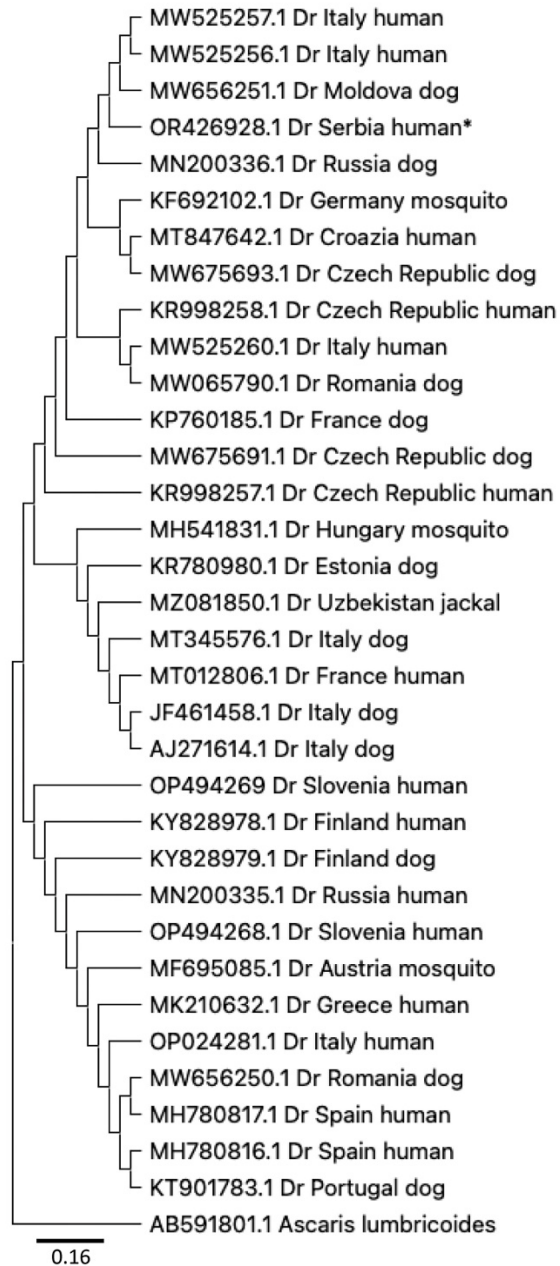
Phylogenetic Analysis

The maximum-likelihood phylogram comparing the *cox1* sequence from this study and representative *D. repens* isolates from animals and humans in Europe was constructed by using MEGA version 11 software and the Kimura 2-parameter distance model. The robustness of nodes was assessed by using 500 bootstrap replicates; *Ascaris lumbricoides* (GenBank accession no. AB591801.1) was the outgroup (Appendix Figure).

In-House ELISA

Serum samples collected from the patient were analyzed by using an ELISA that was prepared in-house and incorporated somatic antigens of *D. repens*. In brief, worms obtained from necropsy of naturally infected dogs were washed, macerated, and sonicated (3 cycles at 70 kHz, 30 s per cycle) in sterile saline solution. The homogenate was centrifuged at 16,000×g for 30 min. The supernatant was dialyzed against 0.01 M phosphate-buffered saline, pH 7.2. The protein concentration was measured by using the Bradford method, and an ELISA microplate was coated with antigens at a final concentration of 0.8 μg/μL. Using the protocol performed in a previous survey (*4*), serum was tested in the solid-phase ELISA at a dilution of 1:80 to detect *D. repens* IgG. Goat anti-human IgG conjugated to horseradish peroxidase (Sigma-Aldrich, https://www.sigmaaldrich.com) was used as a secondary antibody at a 1:40,000 dilution. Optical density was measured at 492 nm on an Easy-Reader instrument (Bio-Rad Laboratories). The cutoff point (optical density = 1.03) was established by calculating the mean value $\pm$3 SD of 30 serum samples obtained from clinically healthy humans (negative controls).

References

1. Genchi M, Ciuca L, Vismarra A, Ciccone E, Cringoli G, Kramer L, et al. Evaluation of alternative reagents on the performance of the modified Knott's test. Vet Parasitol. 2021;298:109555. PubMed https://doi.org/10.1016/j.vetpar.2021.109555

2. Casiraghi M, Anderson TJ, Bandi C, Bazzocchi C, Genchi C. A phylogenetic analysis of filarial nematodes: comparison with the phylogeny of *Wolbachia* endosymbionts. Parasitology. 2001;122:93–103. PubMed https://doi.org/10.1017/s0031182000007149

3. Casiraghi M, Bain O, Guerrero R, Martin C, Pocacqua V, Gardner SL, et al. Mapping the presence of *Wolbachia pipientis* on the phylogeny of filarial nematodes: evidence for symbiont loss during evolution. Int J Parasitol. 2004;34:191–203. PubMed https://doi.org/10.1016/j.ijpara.2003.10.004

4. Tasić-Otašević SA, Gabrielli SV, Tasić AV, Miladinovićtasić NL, Kostić JT, Ignjatović AM, et al. Seroreactivity to *Dirofilaria* antigens in people from different areas of Serbia. BMC Infect Dis. 2014;14:68. PubMed https://doi.org/10.1186/1471-2334-14-68

Appendix Figure. Phylogenetic analysis of partial *cox1* gene sequences from *Dirofilaria repens* detected in this study and from representative *D. repens* isolates from animals and humans from Europe. Evolutionary analysis was conducted by using the maximum-likelihood method and Kimura 2-parameter model with discrete Gamma distribution to model evolutionary rate differences among sites selected by a best-fit model. The robustness of nodes was assessed with 500 bootstrap replicates; *Ascaris lumbricoides* (GenBank accession no. AB591801.1) was the outgroup. Asterisk indicates the *D. repens* sequence from this study (GenBank accession no. OR426928.1). GenBank accession numbers and host species for all sequences are indicated. Scale bar indicates nucleotide substitutions per site.